Especialización en Ultrasonografía Endoscópica Avanzada

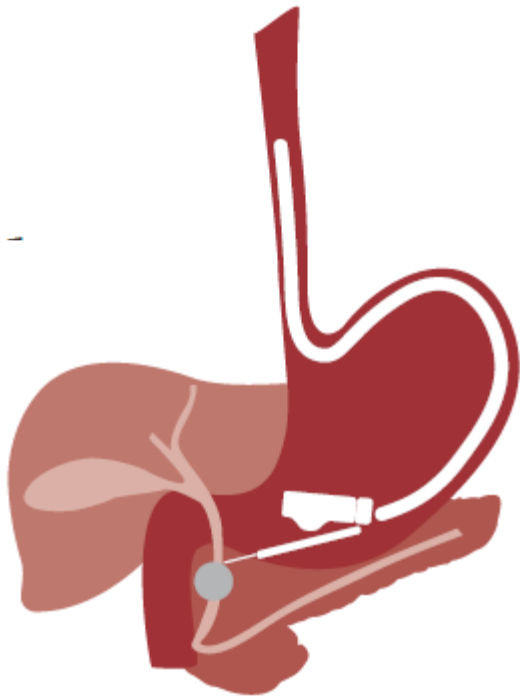

GALERÍA IMÁGENES ECOENDOSCOPIA COLEDOCOLITIASIS

COLEDOCOLITIASIS



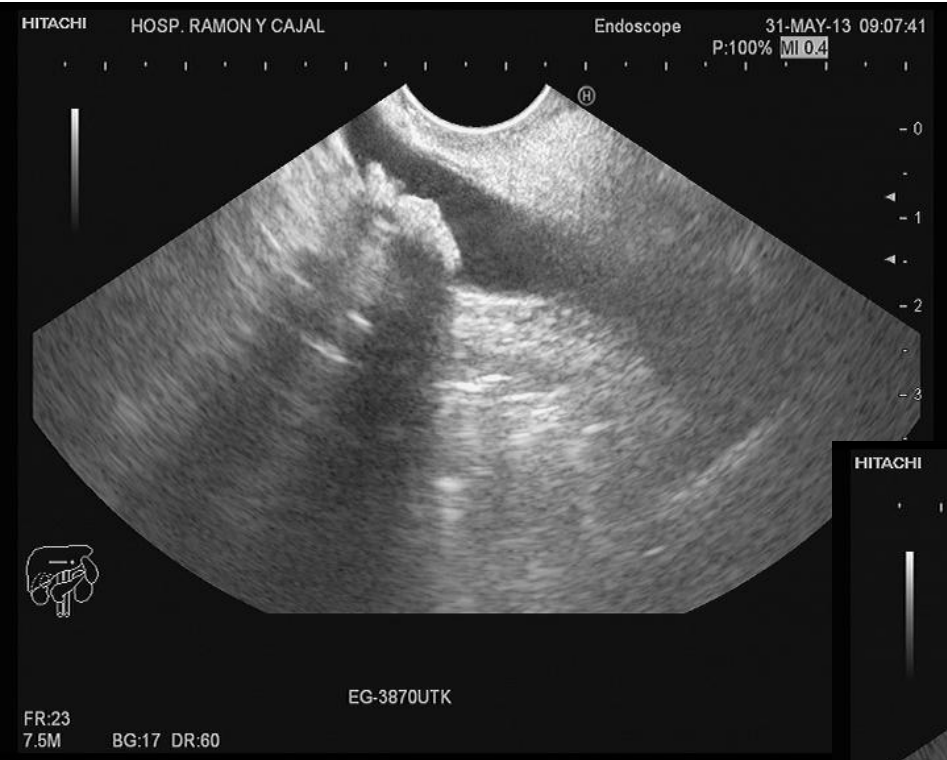

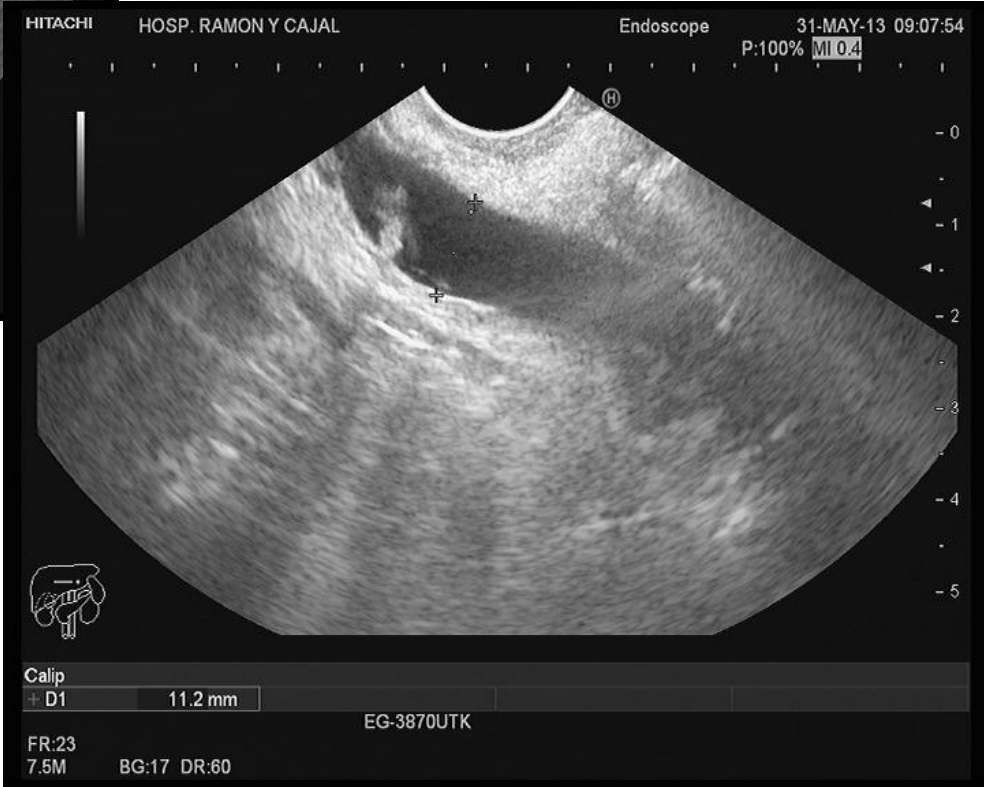

COLEDOCOLITIASIS



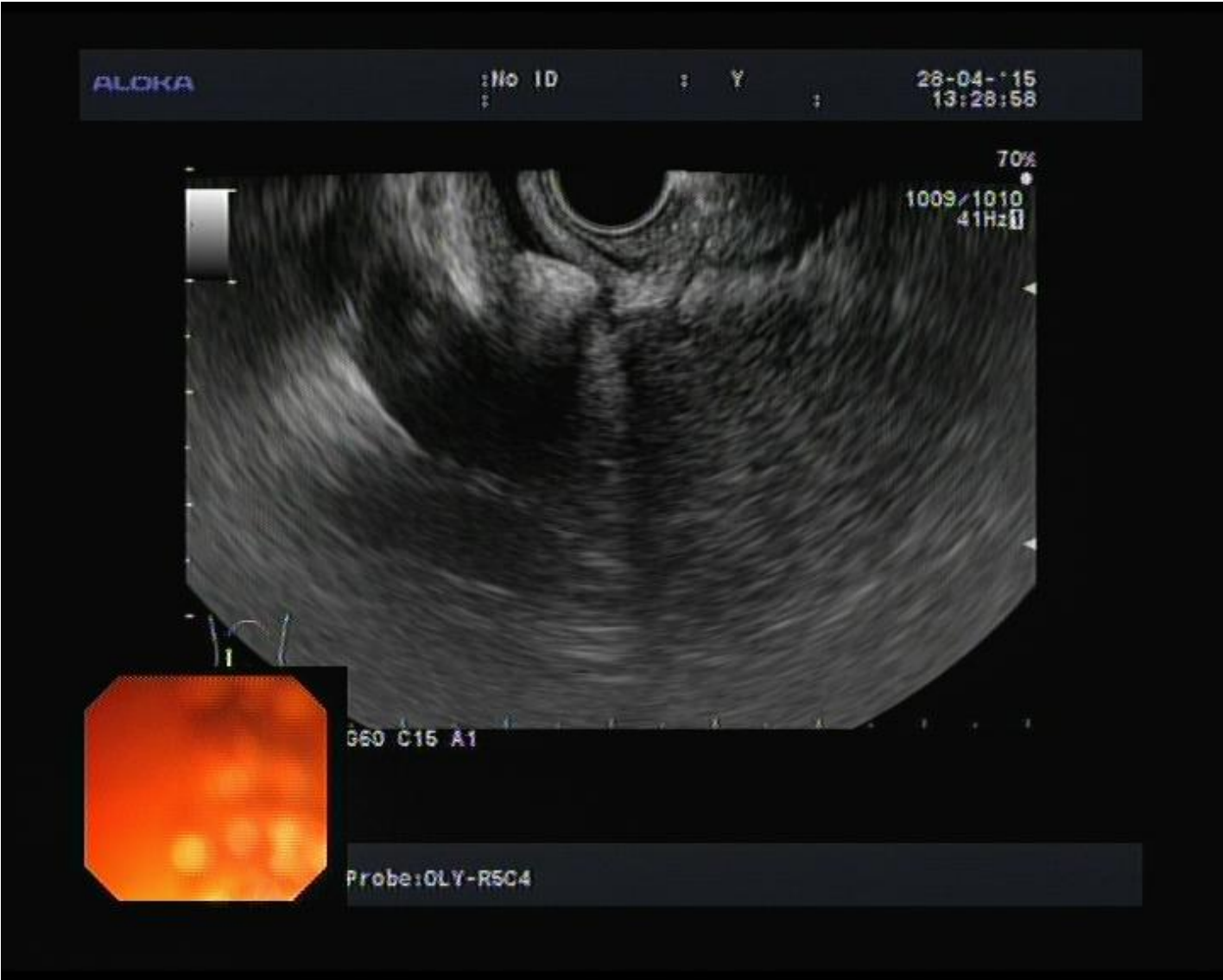

COLEDOCOLITIASIS



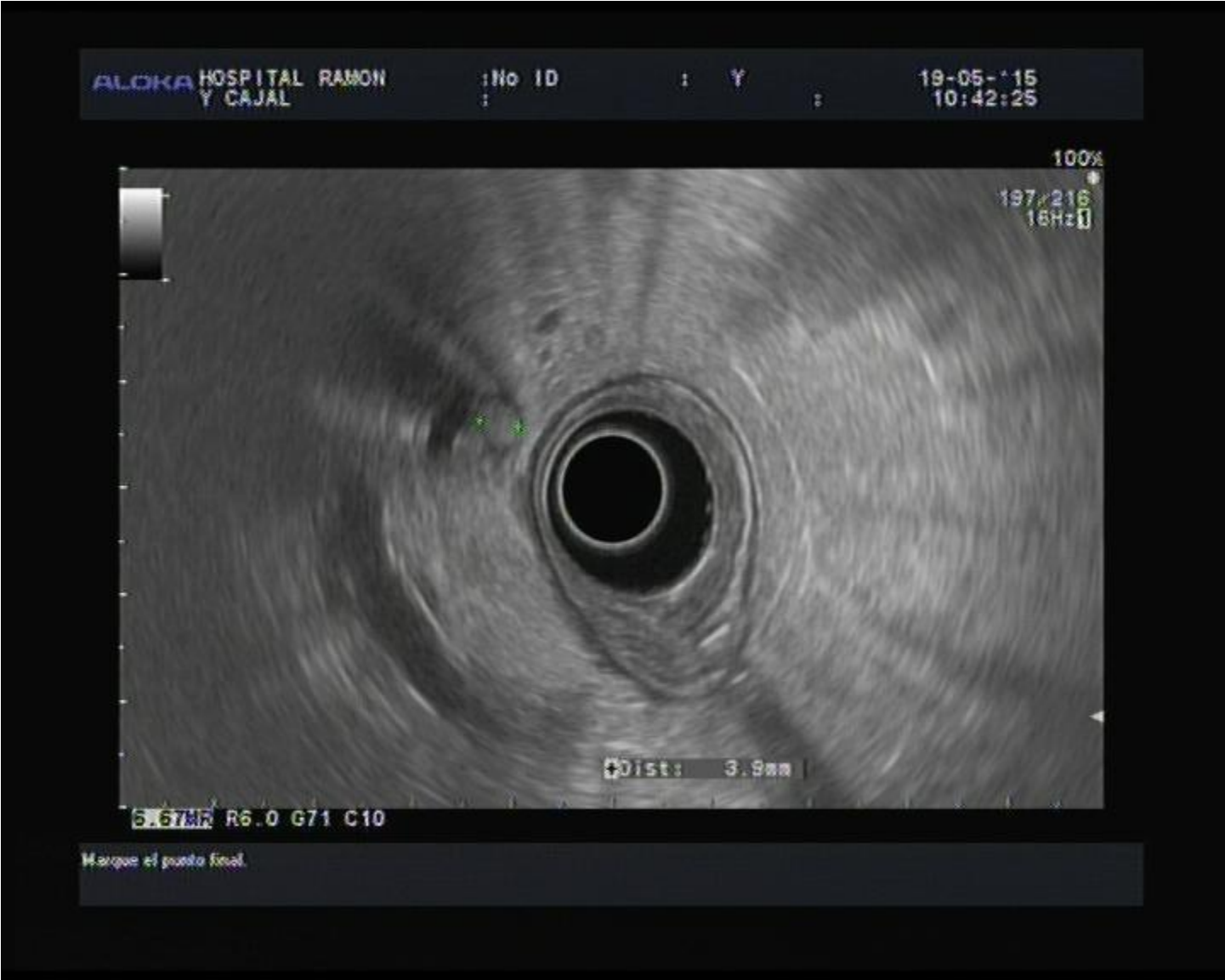

COLEDOCOLITIASIS



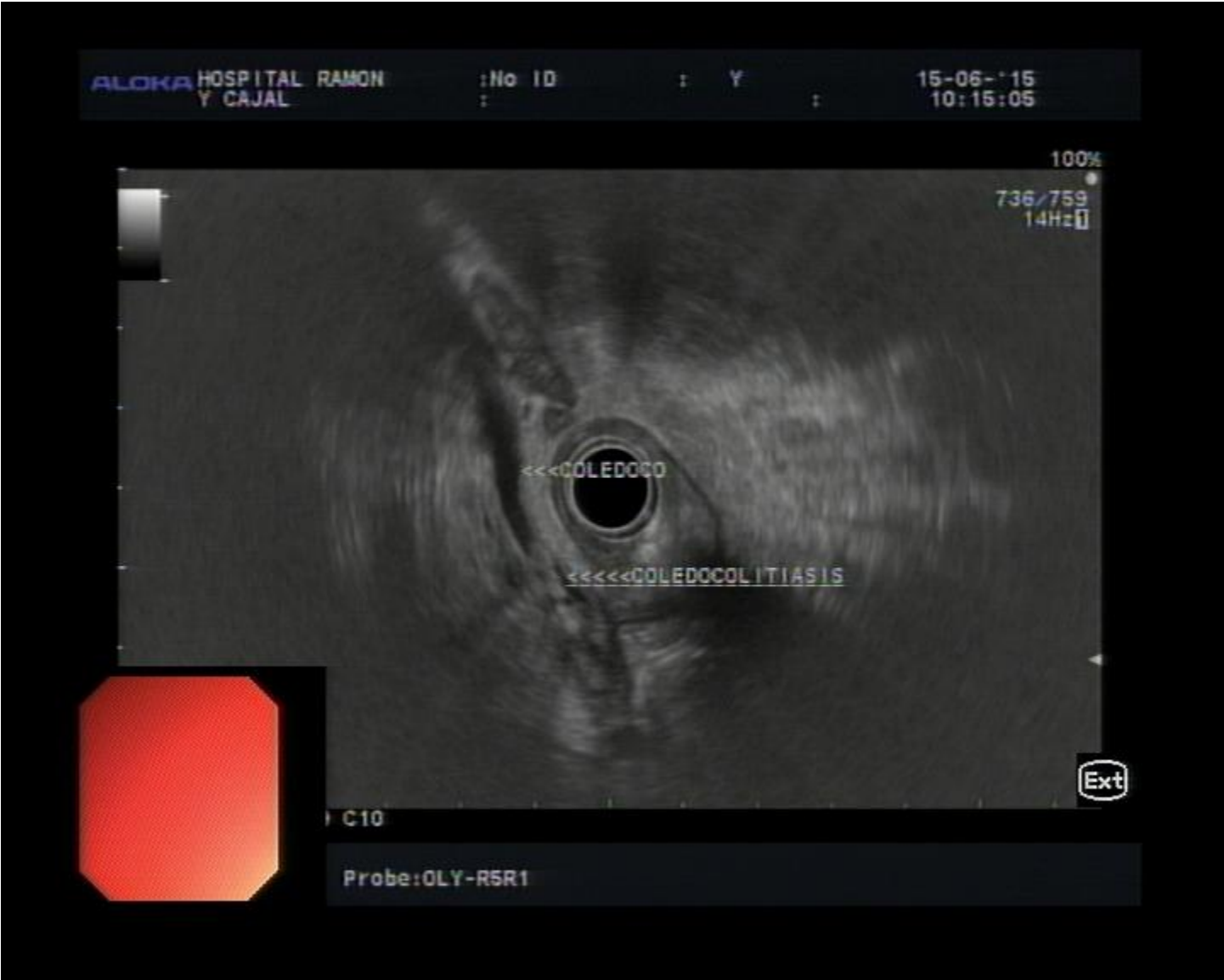

BARRO BILIAR Y COLELITIASIS



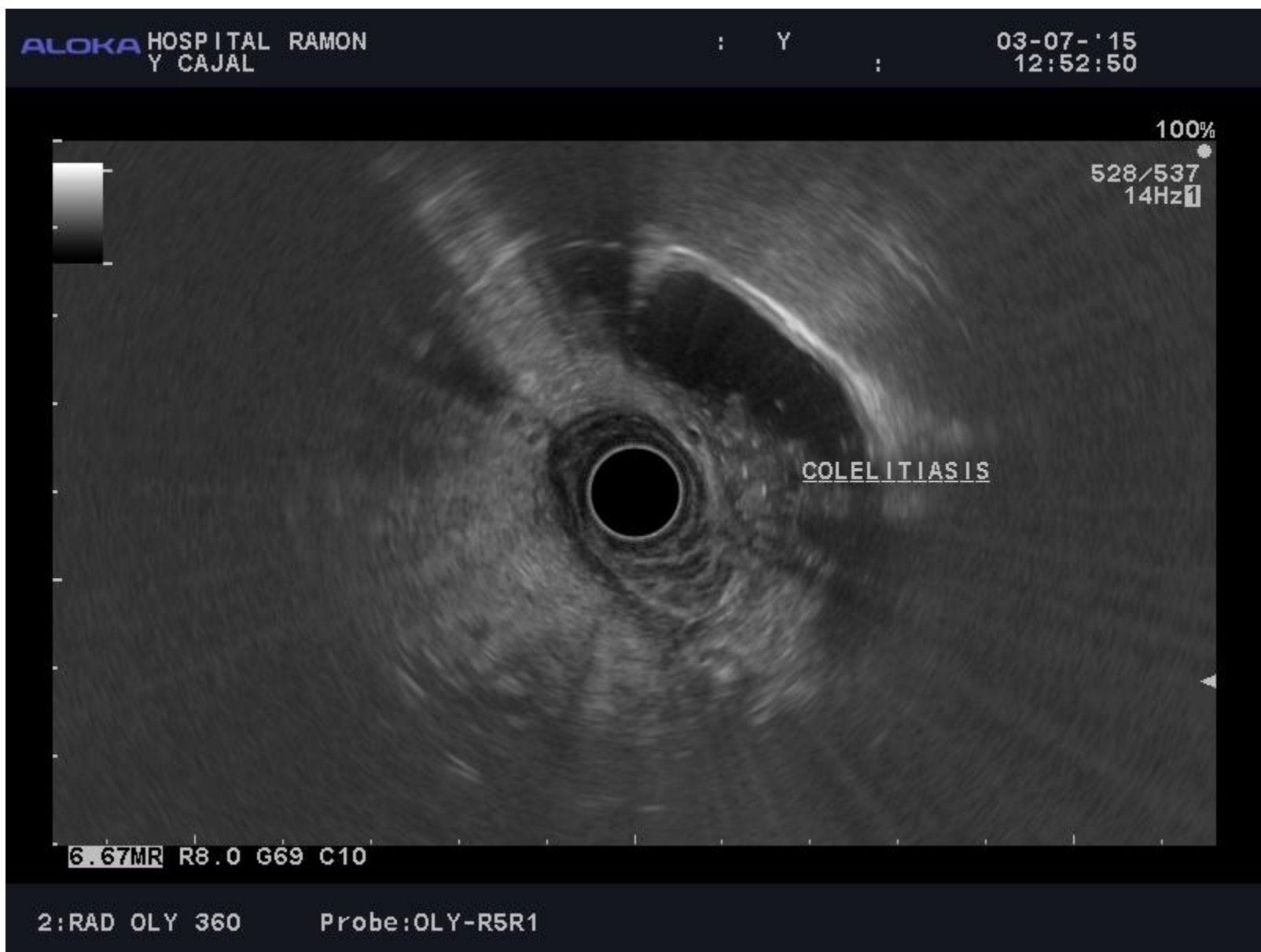

COLEDOCOLITIASIS



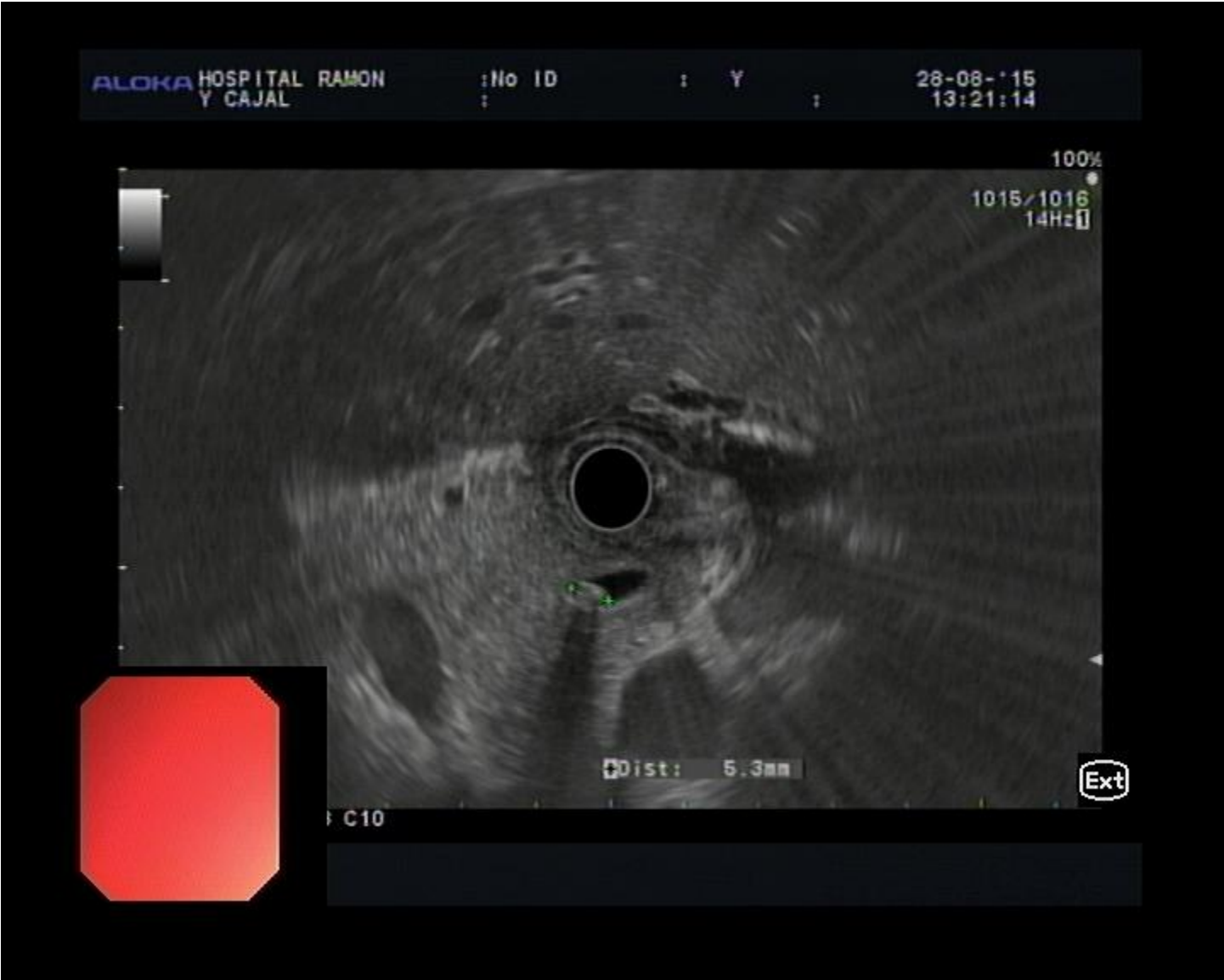

COLEDOCOLITIASIS



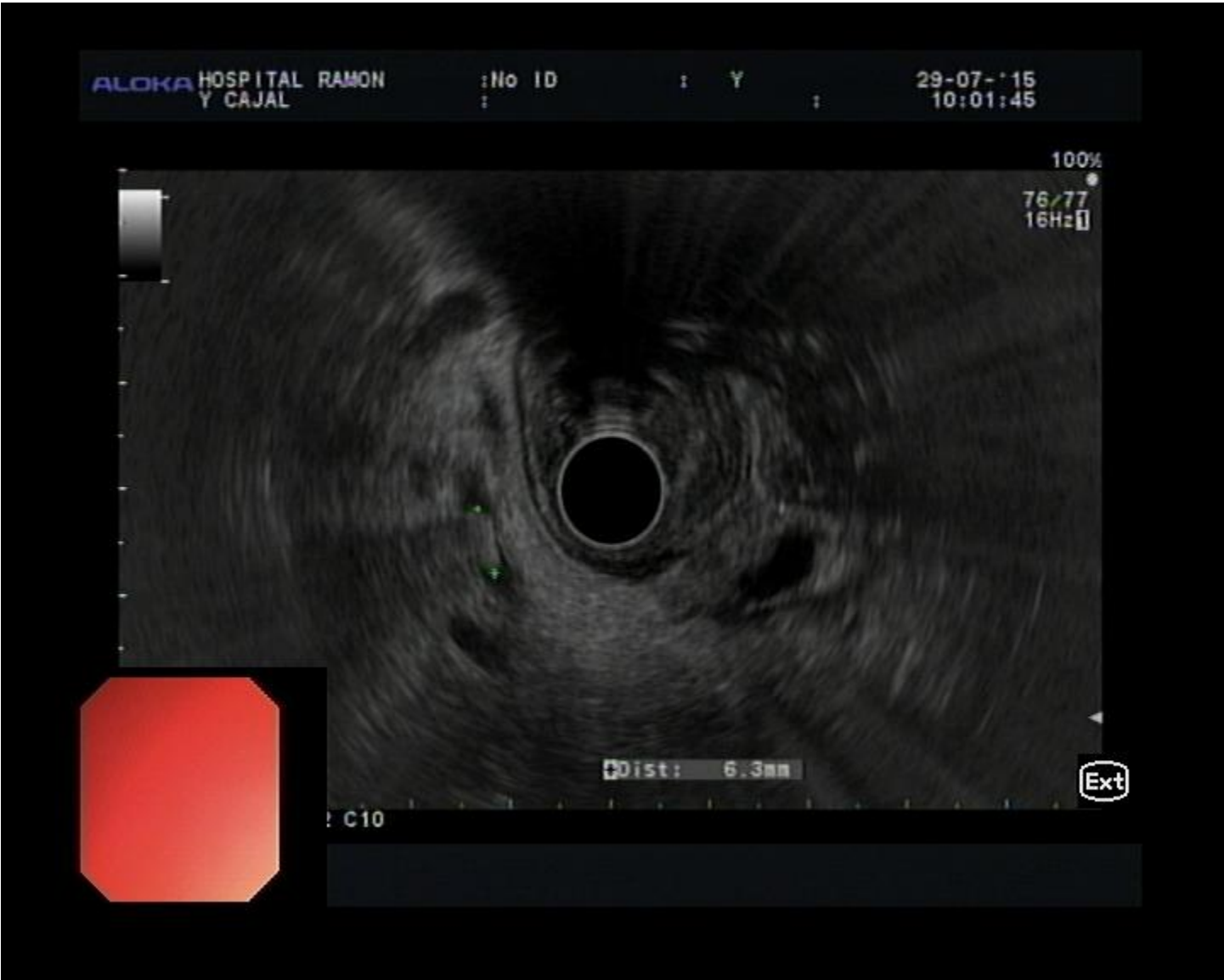

COLEDOCOLITIASIS



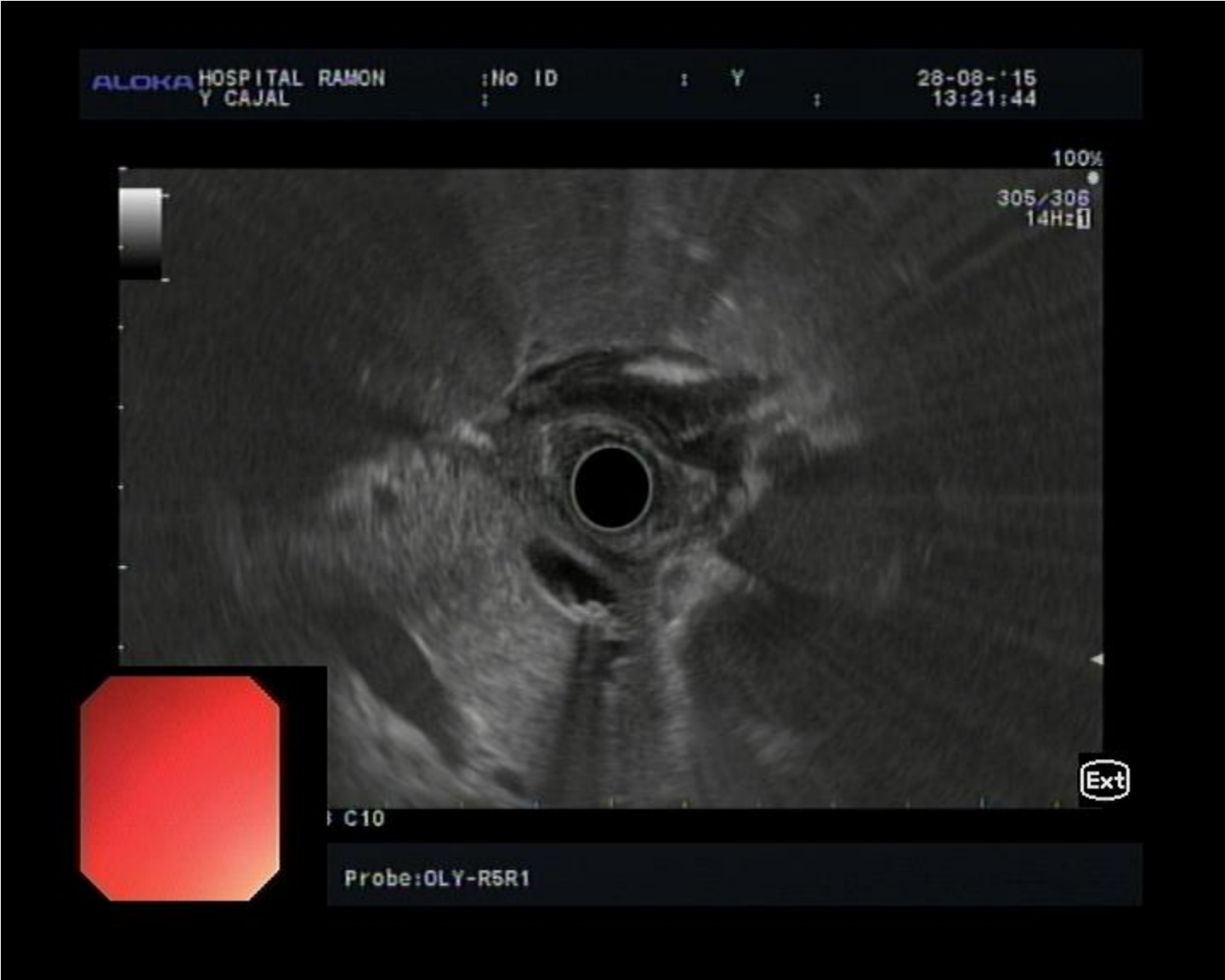

COLEDOCOLITIASIS



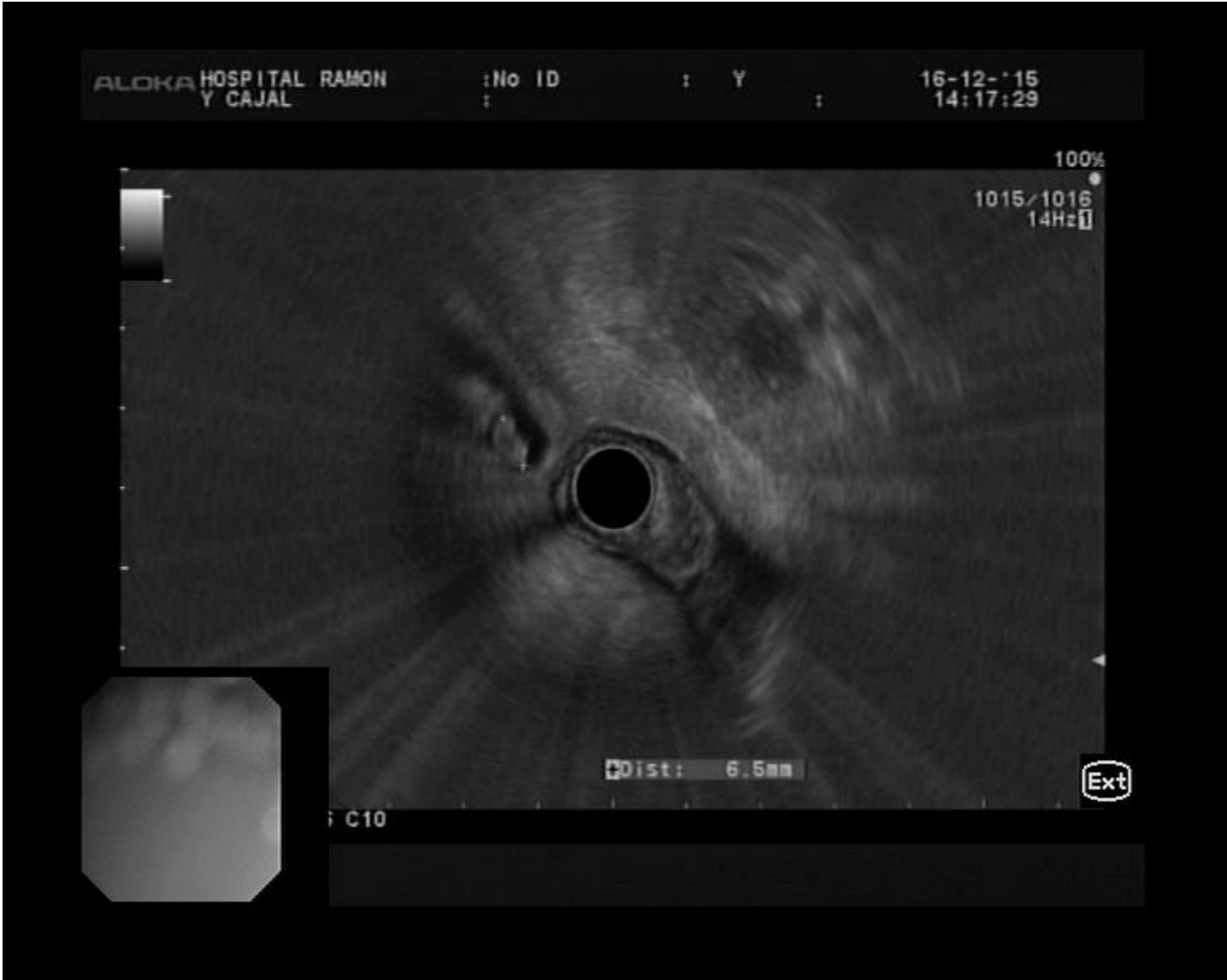

COLEDOCOLITIASIS



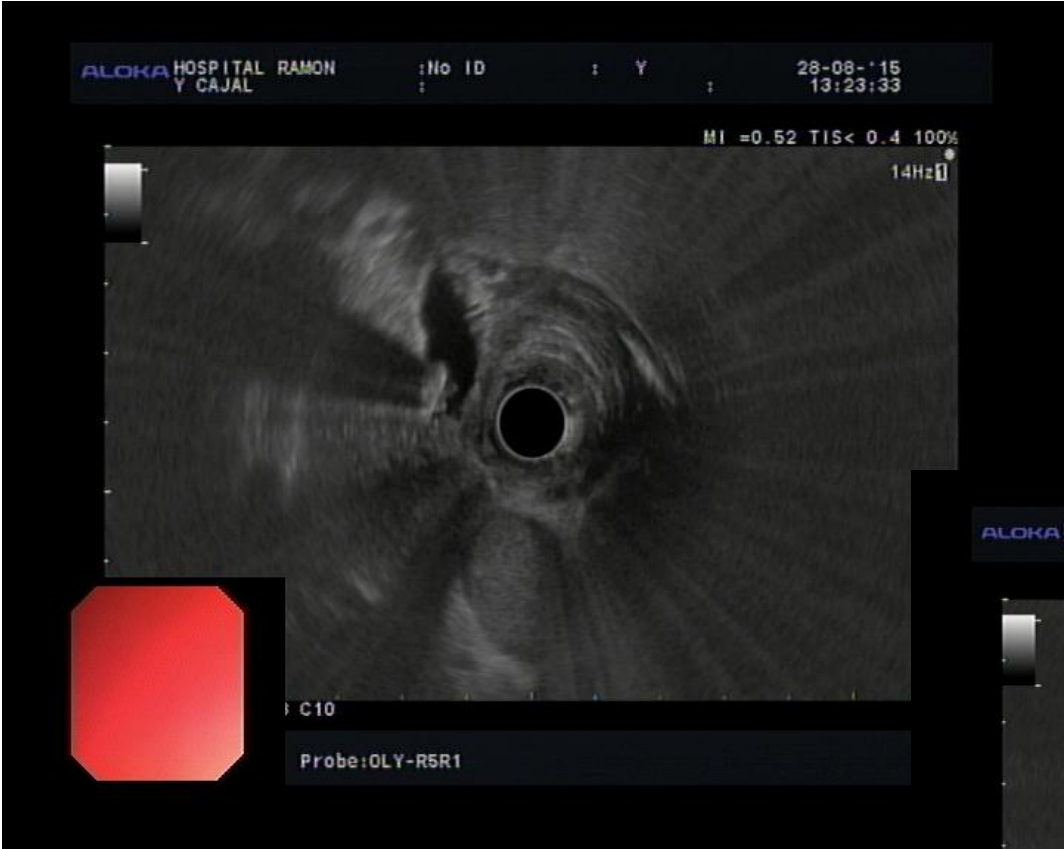

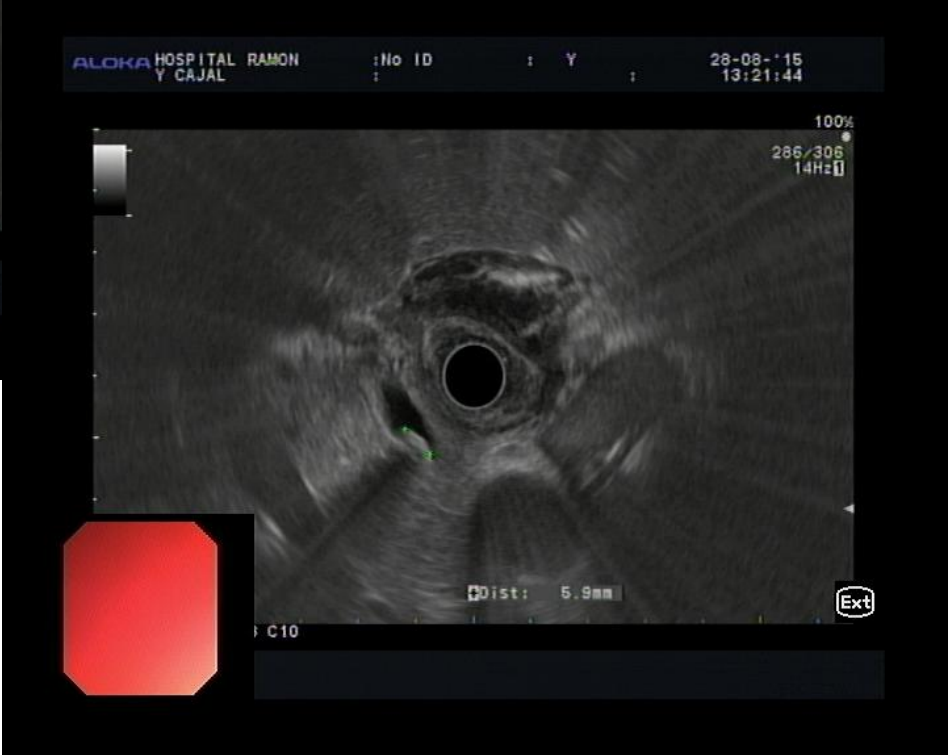

COLEDOCOLITIASIS

COLEDOCOLITIASIS

COLEDOCOLITIASIS

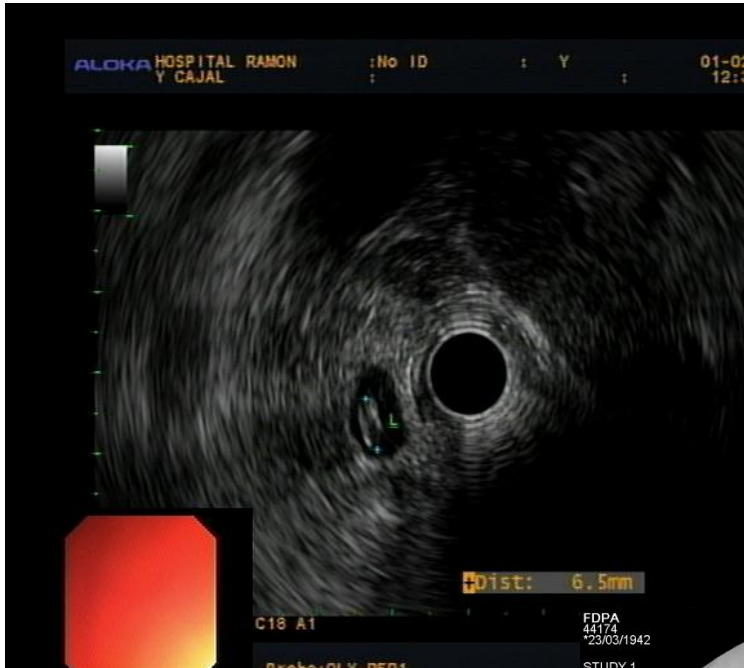

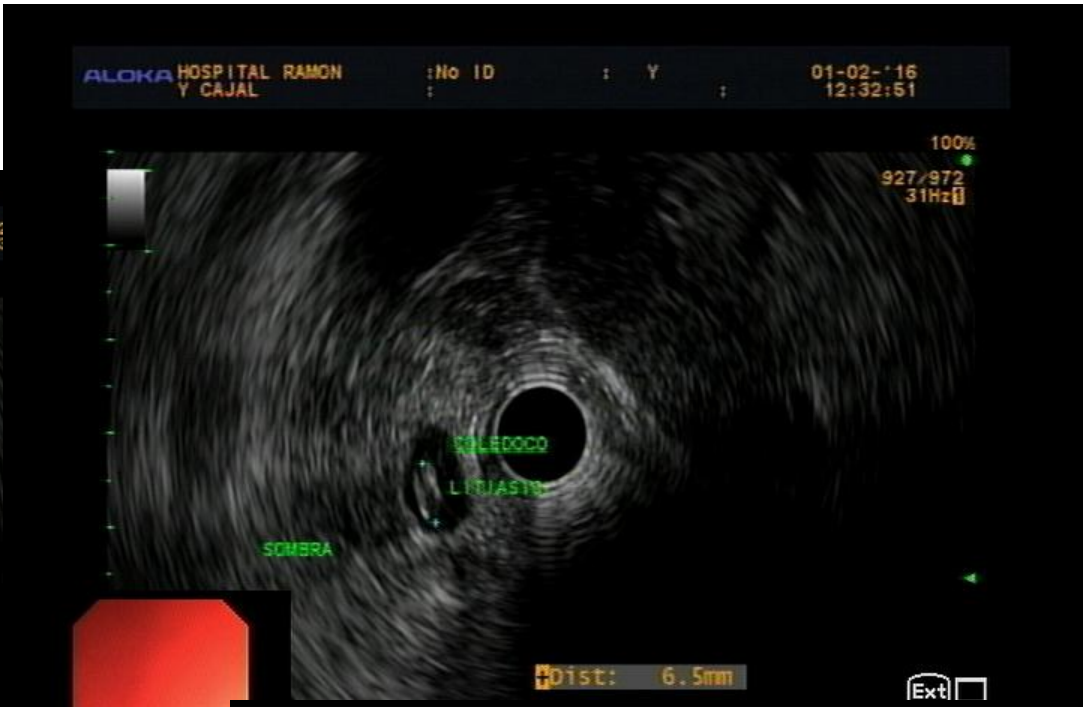

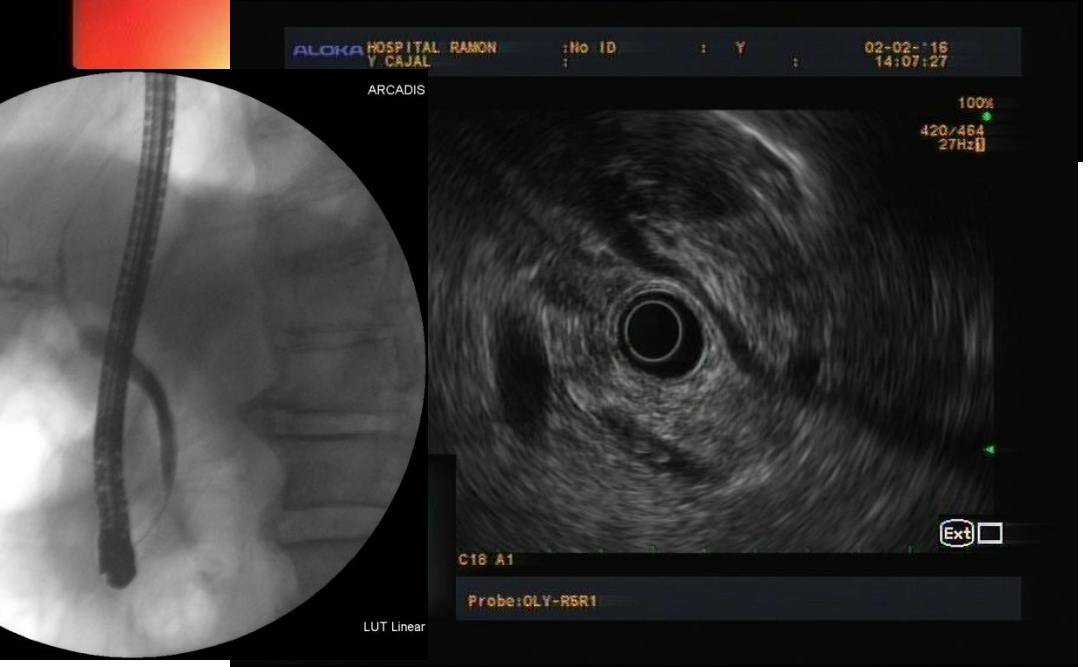

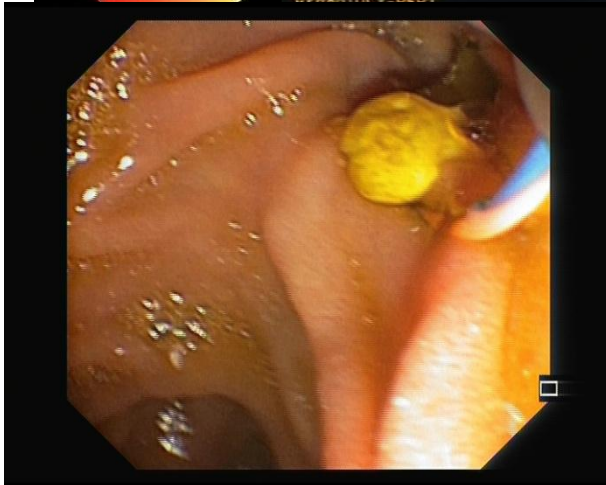

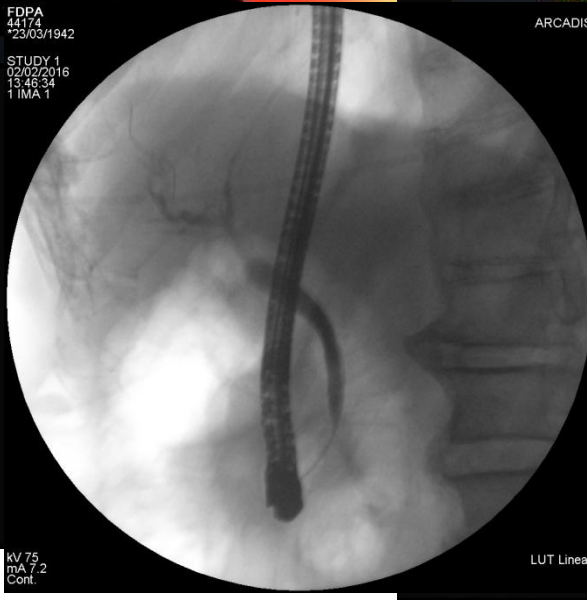

kV 75
mA 7.2
Cont.

COLÉDOCO DILATADO



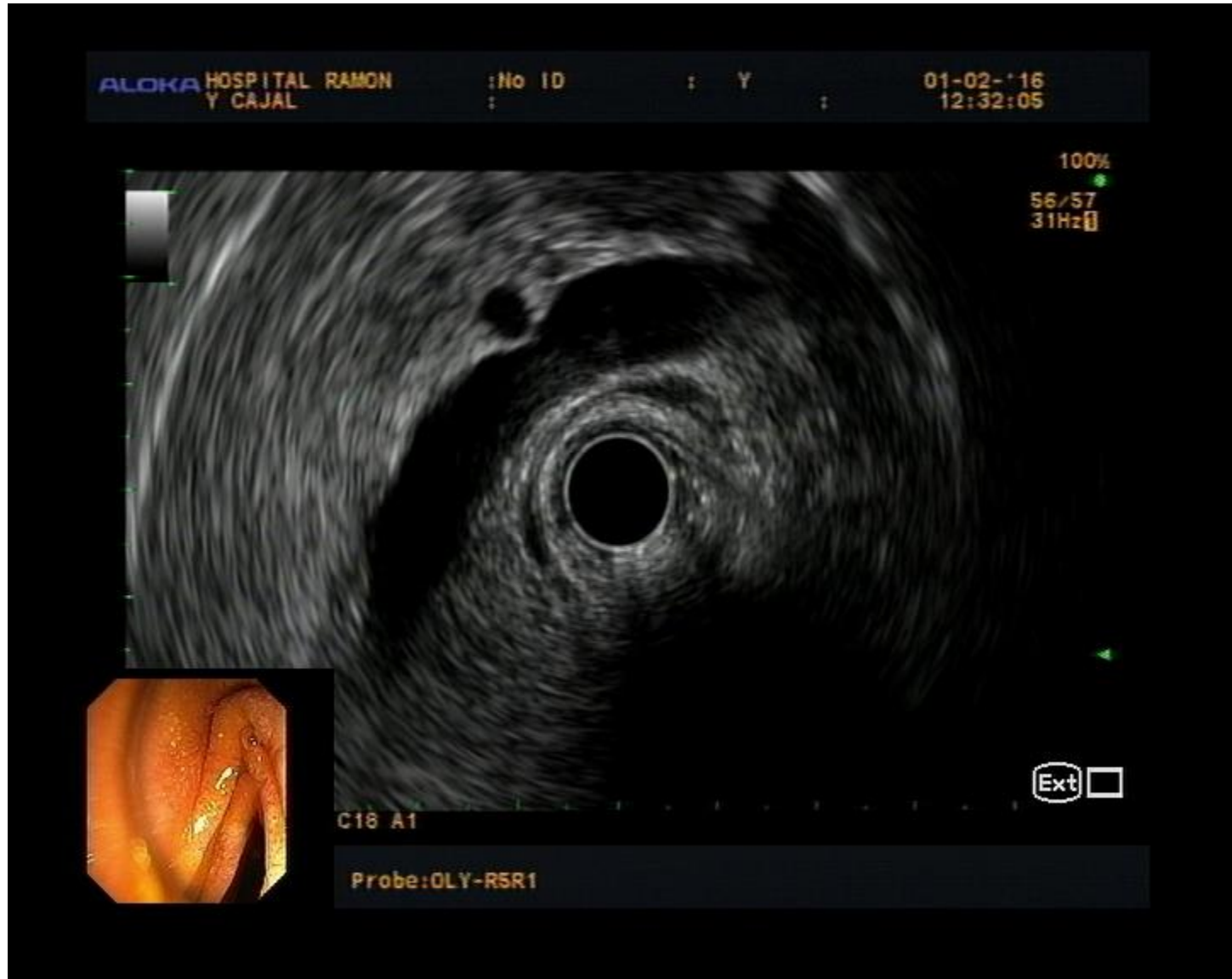

COLEDOCOLITIASIS



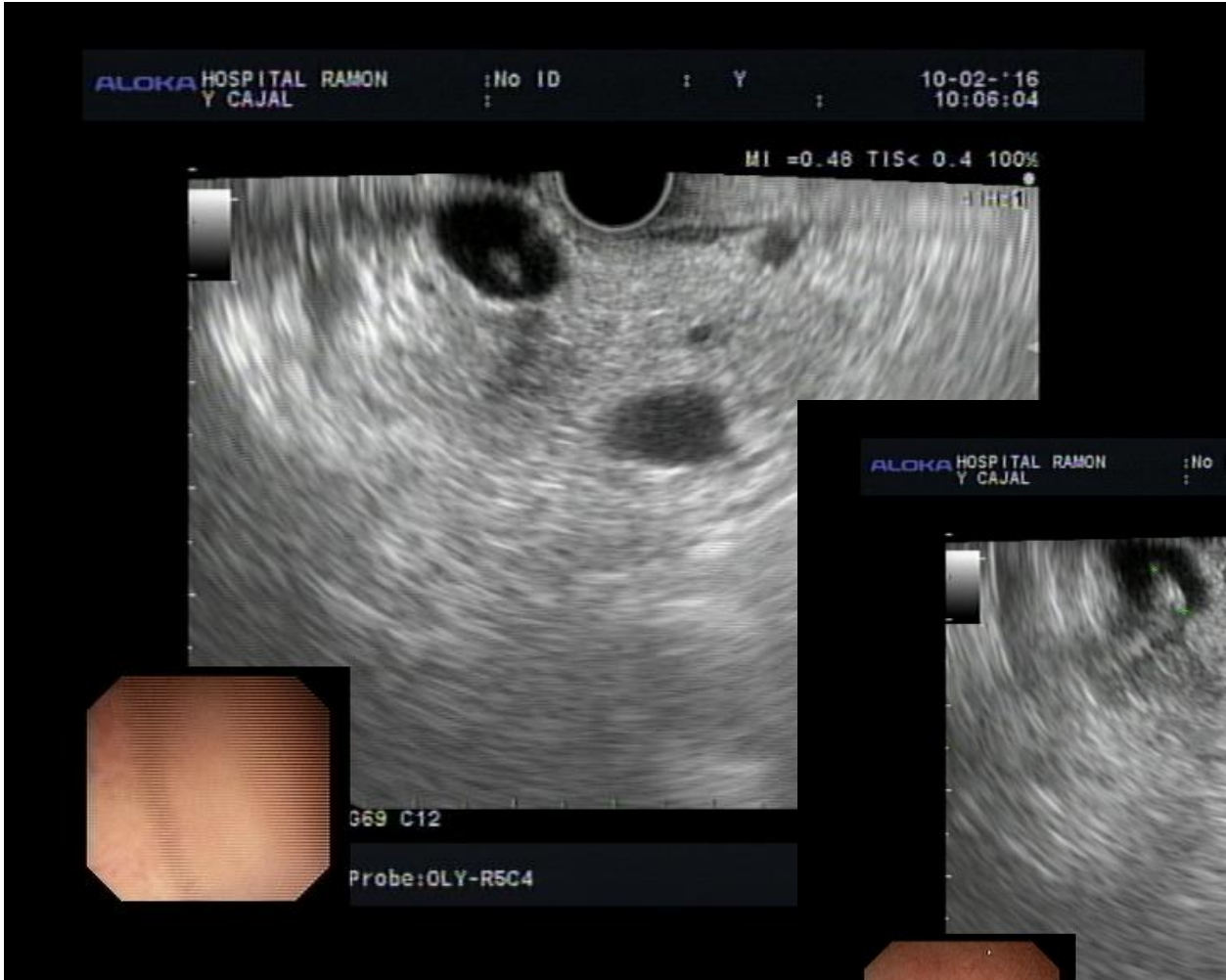

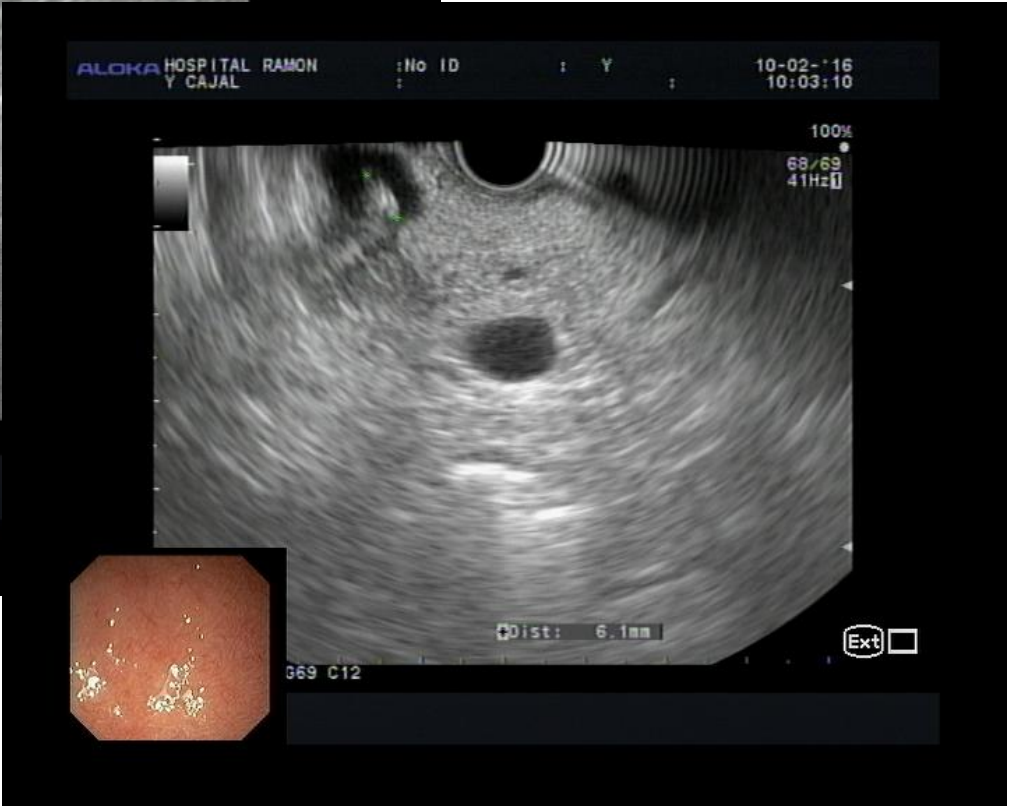

COLEDOCOLITIASIS



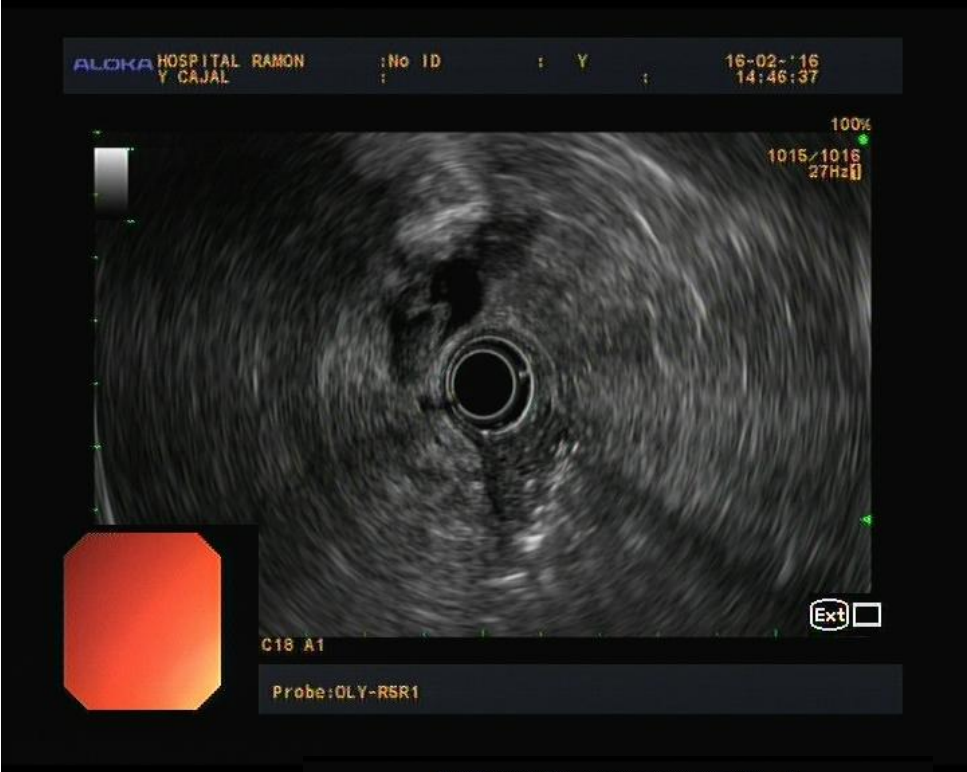

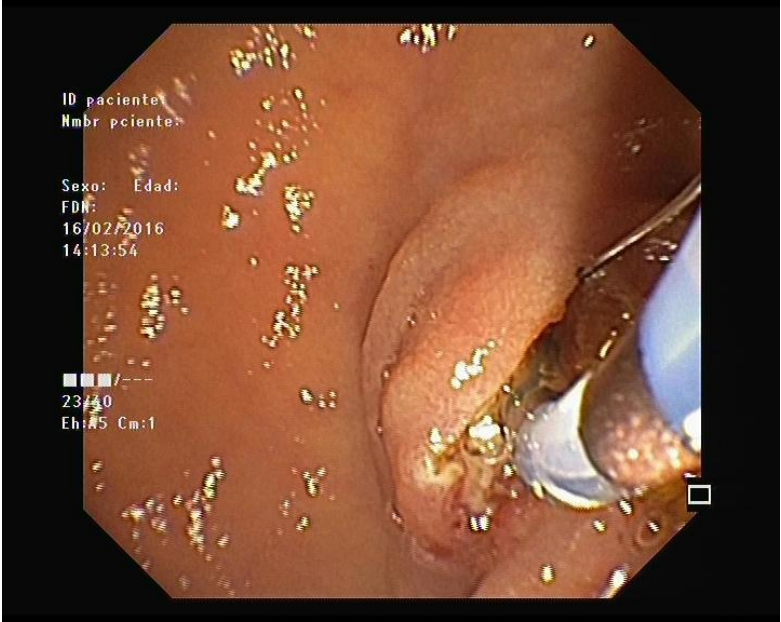

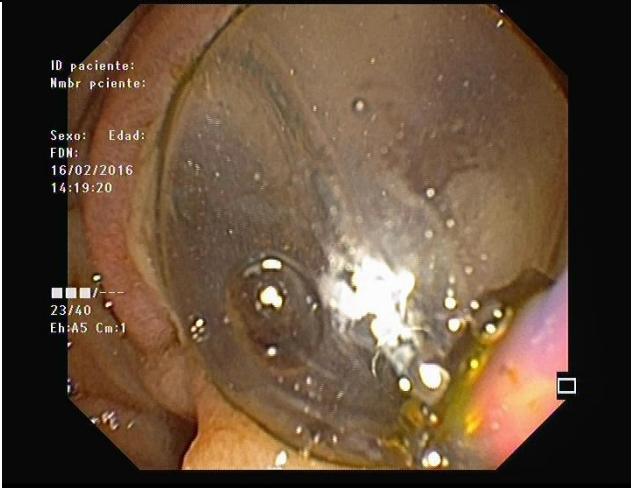

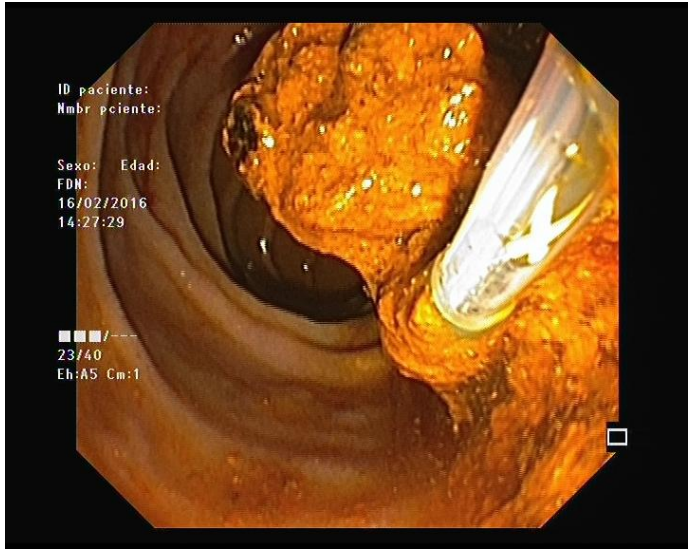

COLEDOCOLITIASIS



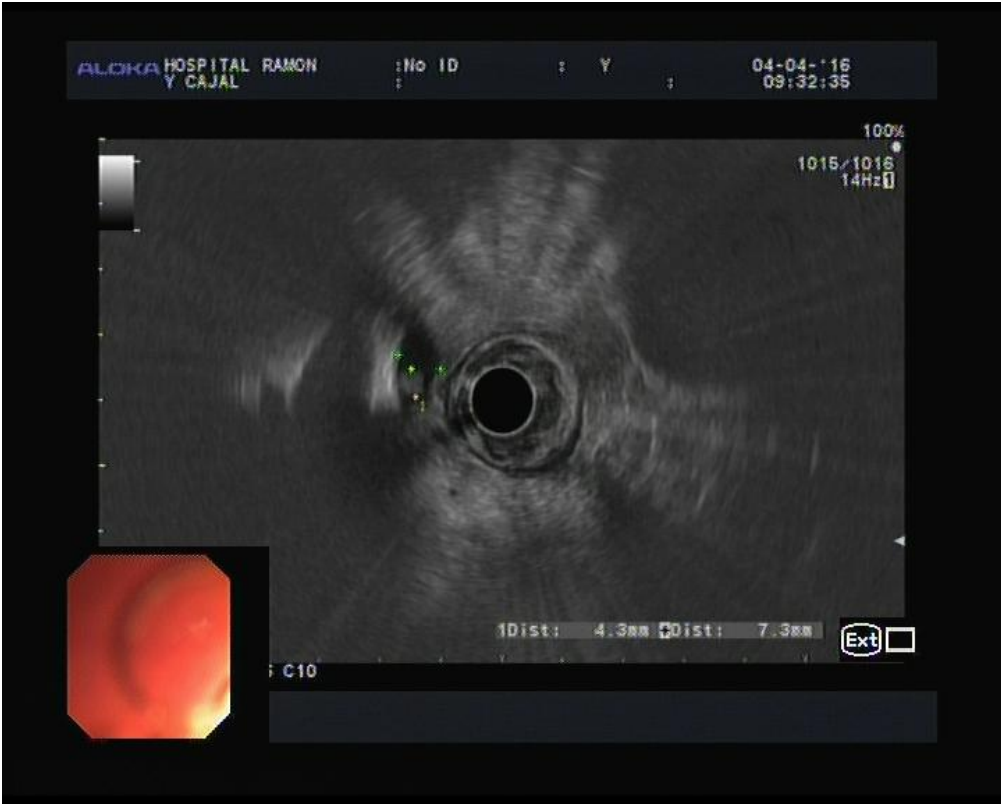

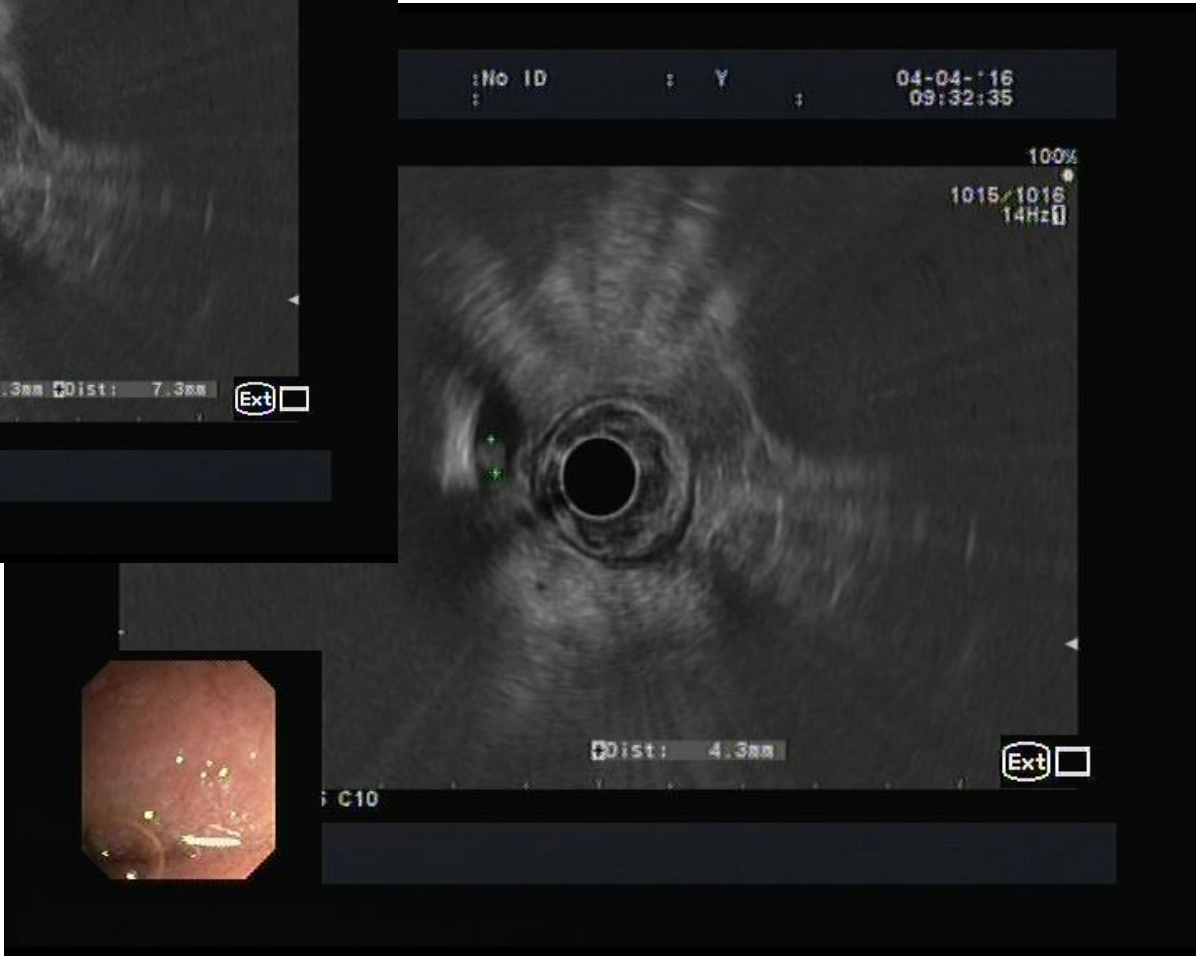

MICROLITIASIS

